

Multifactorial origin of pulmonary hypertension in a child with congenital heart disease, Down syndrome, and *BMPR-2* mutation

Fanny Bajolle¹ , S. Malekzadeh-Milani¹, M. Lévy¹ and D. Bonnet^{1,2}

¹M3C-Necker, Centre de Référence Malformations Cardiaques Congénitales Complexes, Hôpital Universitaire Necker-Enfants malades, Assistance Publique – Hôpitaux de Paris, Paris, France; ²Université de Paris, Paris, France

Abstract

A late preterm infant had pulmonary hypertension caused by a variety of mechanisms leading to complex management. This child had complete atrioventricular septal defect associated with mild left ventricular hypoplasia and Down syndrome diagnosed prenatally. The mother had been treated by antiretroviral HIV treatment during pregnancy. Aortic coarctation was diagnosed and rapidly repaired. After surgery, he required noninvasive ventilation for persisting elevated PCO₂. Pulmonary CT scan showed normal bronchial tree, lung parenchymal abnormalities with mosaic aspect and hyperlucent zones, and indirect signs of lung hypoplasia with peripheral microbubbles. During follow-up, severe pulmonary hypertension was diagnosed on echocardiography without recoarctation, significant intracardiac shunting or diastolic dysfunction. The patient died after four months unable to be weaned from noninvasive ventilation. Post mortem lung biopsy showed abnormally muscularized arterioles with intimal fibrosis and pulmonary immaturity. Genetic screening identified a *BMPR-2* mutation. This patient illustrates the multifactorial origin of pulmonary hypertension in the neonatal period. The respective contribution of left-to-right shunt, post-capillary obstruction, and abnormally elevated pulmonary vascular resistances led to perform right heart catheterization to exclude excessive shunting and restrictive physiology of the left heart. Subjects with Down syndrome are also highly susceptible to decreased lung vascular and alveolar growth, which may increase the risk for pulmonary hypertension and lung hypoplasia. This case highlights two issues. The first one is that right heart catheterization should be discussed in neonates with unexplained pulmonary hypertension and the second is to extend indications of genetic testing for pulmonary hypertension genes in neonates who have unusual course of neonatal pulmonary hypertension, particularly in the setting of associated congenital heart disease (CHD).

Keywords

atrioventricular septal defect (AVSD), trisomy 21, developmental lung disease, genetic mutation, antiretroviral HIV

Date received: 4 April 2021; accepted: 5 June 2021

Pulmonary Circulation 2021; 11(3) 1–3

DOI: 10.1177/20458940211027433

Introduction

It is not exceptional that multiple factors contribute to the development of pulmonary hypertension (PH) in children. We report a case of a late preterm infant with PH caused or aggravated by a variety of mechanisms leading to inextricable decision making.

atrioventricular septal defect (AVSD) associated with mild left ventricular hypoplasia and Down syndrome (DS) was admitted at birth. The mother had been treated by antiretroviral HIV treatment (ritonavir, darunavir, and emtricitabine/tenofovir) during pregnancy. The child was started on zidovudine for one month. His HIV-PCR was negative.

Case report

A late preterm male neonate (35 weeks, birth weight 2.1 (fifth percentile)) with prenatal diagnosis of complete

Corresponding author:

Fanny Bajolle, Cardiologie Congénitale et Pédiatrique, Hôpital Necker-Enfants malades, AP-HP, 149 rue de Sèvres, 75015 Paris, France.

Email: fanny.bajolle@aphp.fr



Creative Commons Non Commercial CC BY-NC: This article is distributed under the terms of the Creative Commons Attribution-NonCommercial 4.0 License (<https://creativecommons.org/licenses/by-nc/4.0/>) which permits non-commercial use, reproduction and distribution of the work without further permission provided the original work is attributed as specified on the SAGE and Open Access pages (<https://us.sagepub.com/en-us/nam/open-access-at-sage>).

© The Author(s) 2021
Article reuse guidelines:
sagepub.com/journals-permissions
journals.sagepub.com/home/pul



Complete AVSD with mild left heart hypoplasia and small ventricular septal defect (VSD) was confirmed. Aortic coarctation was rapidly diagnosed and was repaired through left thoracotomy. After surgery, the child required noninvasive ventilation for persisting elevated PCO_2 . Pulmonary CT scan showed normal bronchial tree, lung parenchymal abnormalities located in the left upper lobe and right inferior lobe with mosaic aspect of the lung and hyperlucent zones, and indirect signs of lung hypoplasia with peripheral microbubbles. During follow-up, severe PH was diagnosed on transthoracic echocardiography with an estimated systolic pulmonary arterial pressure of 100 mmHg. Right heart catheterization confirmed severe PH (with pulmonary artery pressure 72/25/44 mmHg and aortic pressure 70/39/50 mmHg) without recoarctation, significant intracardiac shunting nor diastolic dysfunction. Right atrial pressure was 10 mmHg, as well as left atrial pressure (large ostium primum). Based on the Fick Principle, indexed pulmonary vascular resistance (PVRi) was $7.6 \text{ WU} \times \text{m}^2$, QP/QS: 0.7, and cardiac index: 6 l/min/m^2 . He was treated by sildenafil two months after diagnosis without significant improvement. The patient died after four months unable to be weaned from noninvasive ventilation. Post mortem lung biopsy showed abnormally muscularized arterioles with intimal fibrosis (Fig. 1). The intimal lesions were highly cellularized indicating an active process. Venous vessels and lymphatic were normal as well as vessel organization. Alveoli wall were thickened as observed in pulmonary immaturity. As current practice in atypical cases with lung development anomalies, a PH genetic panel was performed in our dedicated PH lab and identified a heterozygote *BMPR-2* mutation (c.1969C>T).

Discussion

This patient illustrates the multifactorial origin of PH in the neonatal period. Indeed, the AVSD is an obvious cause of PH but the VSD was small and should have been restrictive if pulmonary resistances had normally dropped after birth. The role of the atrial shunting aggravated by the small size of the left ventricle was a possible mechanism for severe neonatal PH.¹ The association of elevated PVR with left heart obstructive disease is also known in neonates.¹ The respective contribution of left-to-right shunt, abnormally elevated PVR, and post-capillary obstruction led to perform right heart catheterization in this infant to exclude excessive shunting and restrictive physiology of the left heart.

Newborn infants with DS are at high risk of developing severe persistent PH of the newborn.² They also have more aggressive pulmonary vascular disease secondary to congenital heart defects compared to children without DS.² While the mechanisms that increase PH susceptibility of infants with DS are incompletely understood, lung hypoplasia with decreased alveolarization, peripheral lung cysts, and persistence of the double-capillary network has been described.³ In this patient, we showed alveolar simplification (Fig. 1a and b) but we did not see double capillary network, prominent bronchial artery circulation nor intrapulmonary connections in form of bronchopulmonary anastomoses. Recent work has shown that three antiangiogenic genes are present on chromosome 21, and are each overexpressed in human fetal and infant lung tissue.⁴ Experimentally, early disruption of angiogenic signaling decreases vascular growth and increases the risk for PH, and also impairs distal airspace growth.⁵ Laboratory and clinical findings suggest that subjects with DS are highly

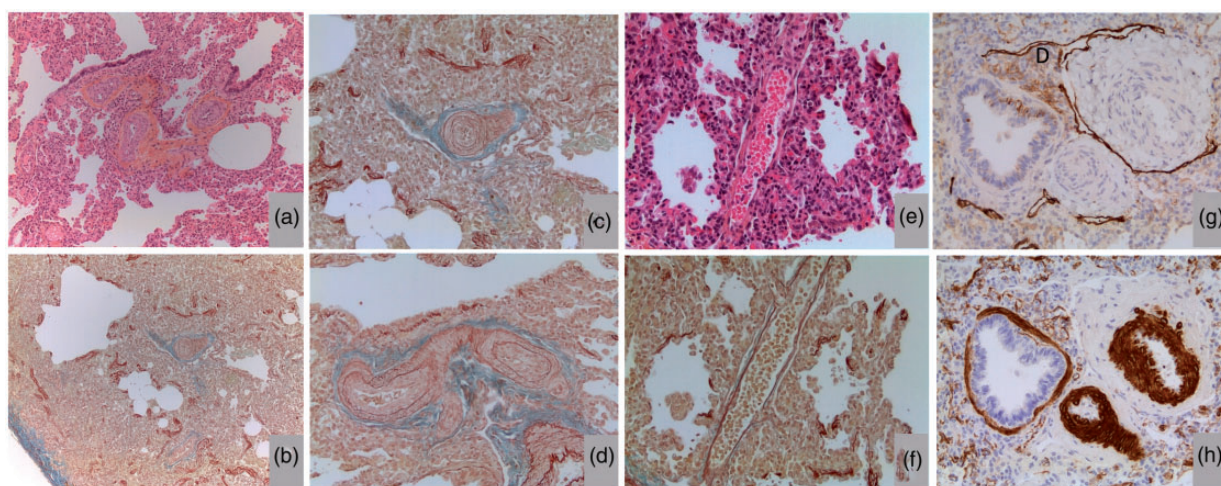

Fig. 1. Post mortem lung biopsy showing severe pulmonary arterial lesions and thickening of alveolar walls but without anomalies of pulmonary veins nor bronchial circulation. (a) and (b): HES and orcein staining showing $\times 10$ showing few pulmonary alveoli and thick alveolar wall indicating immature lung; (c) and (d): Orcein staining $\times 10$ and $\times 25$ showing thick-walled intra-acinar pulmonary arteries with severe intimal proliferation and occluded lumen. Note that the surrounding parenchyma exhibits thick-walled and poor ventilated alveoli; (e) and (f): HES and orcein staining $\times 40$ showing normal pulmonary veins without intimal fibrosis nor muscularized wall; (g) and (h): D2-40 immunostaining and actin $\times 25$ showing that vessels surrounding occluded pulmonary arteries are lymphatics and not veins, nor bronchial arteries.

susceptible to decreased lung vascular and alveolar growth, which may increase the risk for PH and lung hypoplasia as in our patient. The current WSPH Paediatric Task Force agreed that the phenotype of DS-related PH is variable and does not universally fit into a single classification group, but that children with DS will be classified as group 3 (“developmental lung disease”) in the absence of CHD. In our patient, chronic ventilation was necessary but PH did not improve while normal PCO₂ and normal oxygenation were normalized.

Genetic factors underlying persistent PH of newborns in a cohort of Chinese neonates had been recently described. Nine patients were identified as harboring genetic variants, including three with pathogenic/likely pathogenic variants in *TBX4* and *BMPR-2* and six with variants of unknown significance in *BMPR-2*, *SMAD9*, *TGFBI*, *KCNA5* and *TRPC6*.⁶ Three single nucleotide polymorphisms (SNPs) in *CPS1* and one SNP in *NOTCH3* were significantly associated with persistent PH of the newborn. *CPS1* and *SMAD9* were identified as risk genes for persistent PH of the newborn.⁶ Currently, no *BMPR-2* mutation associated to DS had been reported in this setting.

In addition, it is known that perinatally HIV-exposed but uninfected children had cardiac effect after birth.⁷ Zidovudine was also suggested to affect the structural development of the human fetal lung in vitro. Disentangling these different mechanisms and identifying the most important contributor is challenging, indeed impossible. Hitherto, however, this case highlights two issues to our opinion. The first one is that right heart catheterization should be discussed in all neonatal cases when non-invasive informations cannot confirm the role of the congenital heart defect in the persistence of high PVR during the neonatal period or when these informations are ambiguous. The second issue is to extend indications of genetic testing for mutations/variants of the known PH genes in neonates who have unusual course of neonatal PH, particularly in the setting of associated congenital heart disease. Here, we were surprised to find a mutation in the *BMPR-2* gene as they have rarely been observed in congenital heart diseases with PH,⁸ while *TBX4* and *SOX17* mutations are increasingly reported.⁹ Rare variants in *SOX17* are associated with pulmonary arterial hypertension with congenital heart disease.¹⁰ This unusual case is an example of multifactorial origin of neonatal PH or an illustration of the multiple hits that could lead to irreversible pulmonary vascular disease or neonatal maladaptation.

Conflict of interest

The author(s) declare that there is no conflict of interest.

Author contributions

F.B. collected the data, drafted the manuscript, and revised the manuscript. S.M.-M., M.L., and D.B. critically reviewed and

revised the manuscript. All authors approved the final manuscript as submitted and agree to be accountable for all aspects of the work.

Acknowledgements

We would like to thank the patient’s family for their consent to publish this report.

Funding

This research received no specific grant from any funding agency in the public, commercial, or not-for-profit sectors.

ORCID iD

Fanny Bajolle  <https://orcid.org/0000-0002-1106-0987>

References

- Rosenzweig EB, Abman SH, Adatia I, et al. Paediatric pulmonary arterial hypertension: updates on definition, classification, diagnostics and management. *Eur Respir J* 2019; 53: 1801916.
- Bush D, Galambos C, Ivy DD, et al. Clinical characteristics and risk factors for developing pulmonary hypertension in children with Down syndrome. *J Pediatr* 2018; 202: 212.e2–219.e2.
- Bush D, Abman SH and Galambos C. Prominent intrapulmonary bronchopulmonary anastomoses and abnormal lung development in infants and children with Down syndrome. *J Pediatr* 2017; 180: 156.e1–162.e1.
- Galambos C, Minic AD, Bush D, et al. Increased lung expression of anti-angiogenic factors in Down syndrome: potential role in abnormal lung vascular growth and the risk for pulmonary hypertension. *PLoS One* 2016; 11: e0159005.
- Sanchez O, Marcos E, Perros F, et al. Role of endothelium-derived CC chemokine ligand 2 in idiopathic pulmonary arterial hypertension. *Am J Respir Crit Care Med* 2007; 176: 1041–1047.
- Liu X, Mei M, Chen X, et al. Identification of genetic factors underlying persistent pulmonary hypertension of newborns in a cohort of Chinese neonates. *Respir Res* 2019; 20: 174.
- Lipshultz SE, Miller TL, Wilkinson JD, et al. Cardiac effects in perinatally HIV-infected and HIV-exposed but uninfected children and adolescents: a view from the United States of America. *J Int AIDS Soc* 2013; 16: 18597.
- Liu D, Liu QQ, Guan LH, et al. *BMPR2* mutation is a potential predisposing genetic risk factor for congenital heart disease associated pulmonary vascular disease. *Int J Cardiol* 2016; 211: 132–136.
- Hernandez-Gonzalez I, Tenorio J, Palomino-Doza J, et al. Clinical heterogeneity of pulmonary arterial hypertension associated with variants in *TBX4*. *PLoS One* 2020; 15: e0232216.
- Zhu N, Welch CL, Wang J, et al. Rare variants in *SOX17* are associated with pulmonary arterial hypertension with congenital heart disease. *Genome Med* 2018; 10: 56.